

Fig. 1A

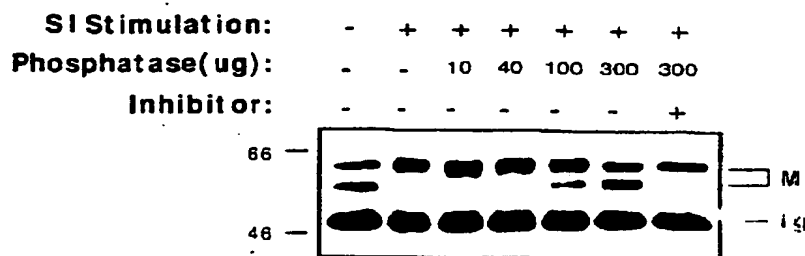

Fig. 1B

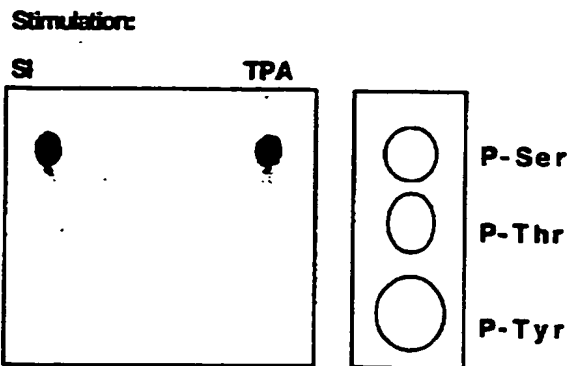

Fig. 2A

Fig. 2B

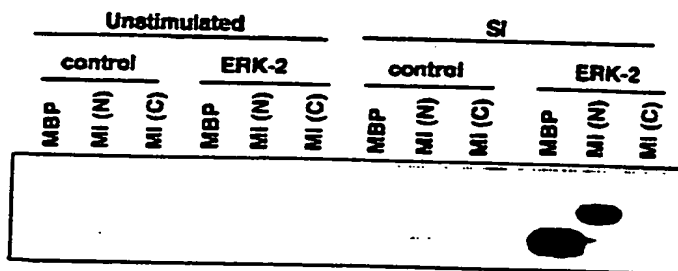

Fig. 3A

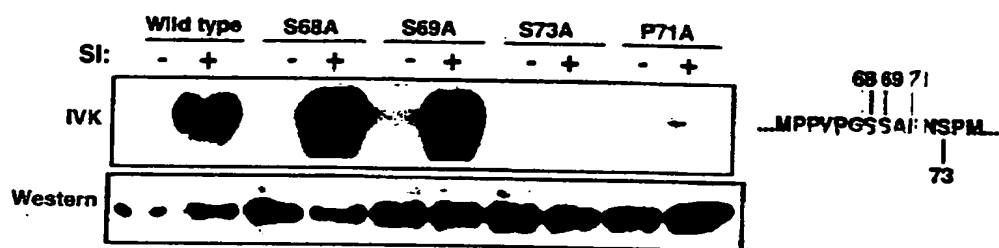

Fig. 3B

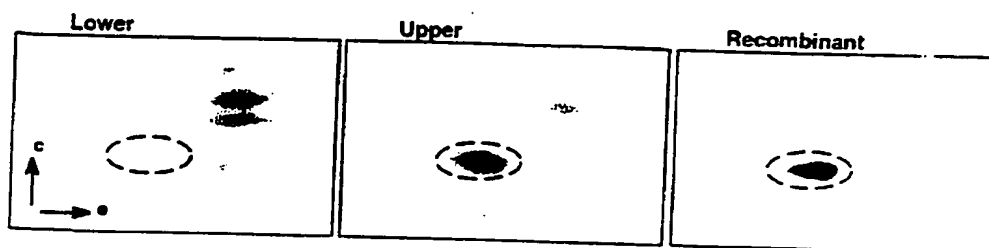

Fig. 3C

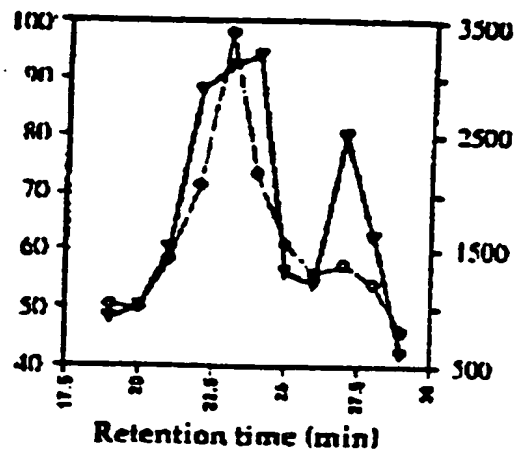

Fig. 3D

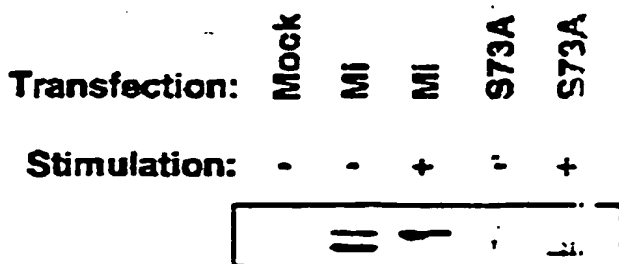

Fig. 3E

06EFTD" E8262260

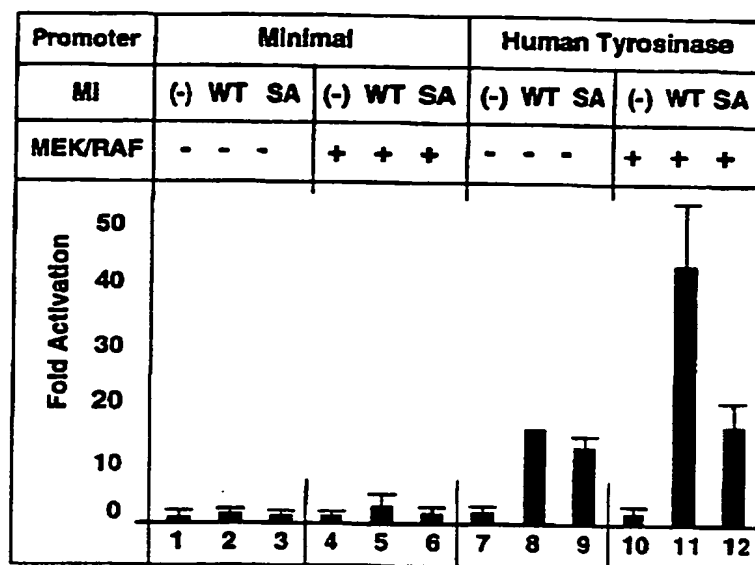

Fig. 4A

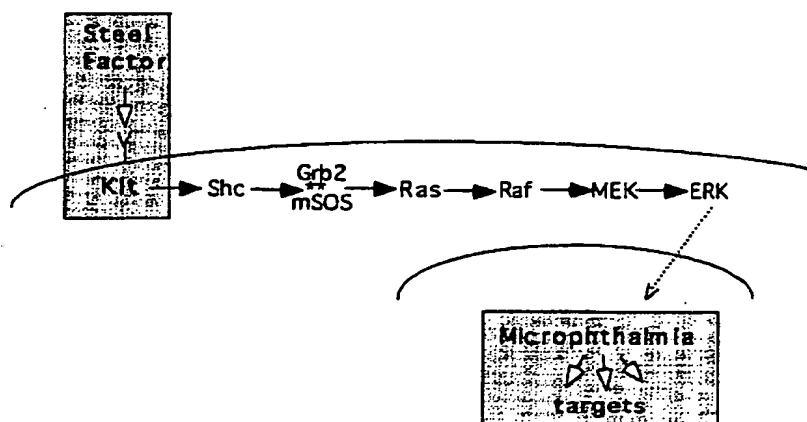

Fig. 4B

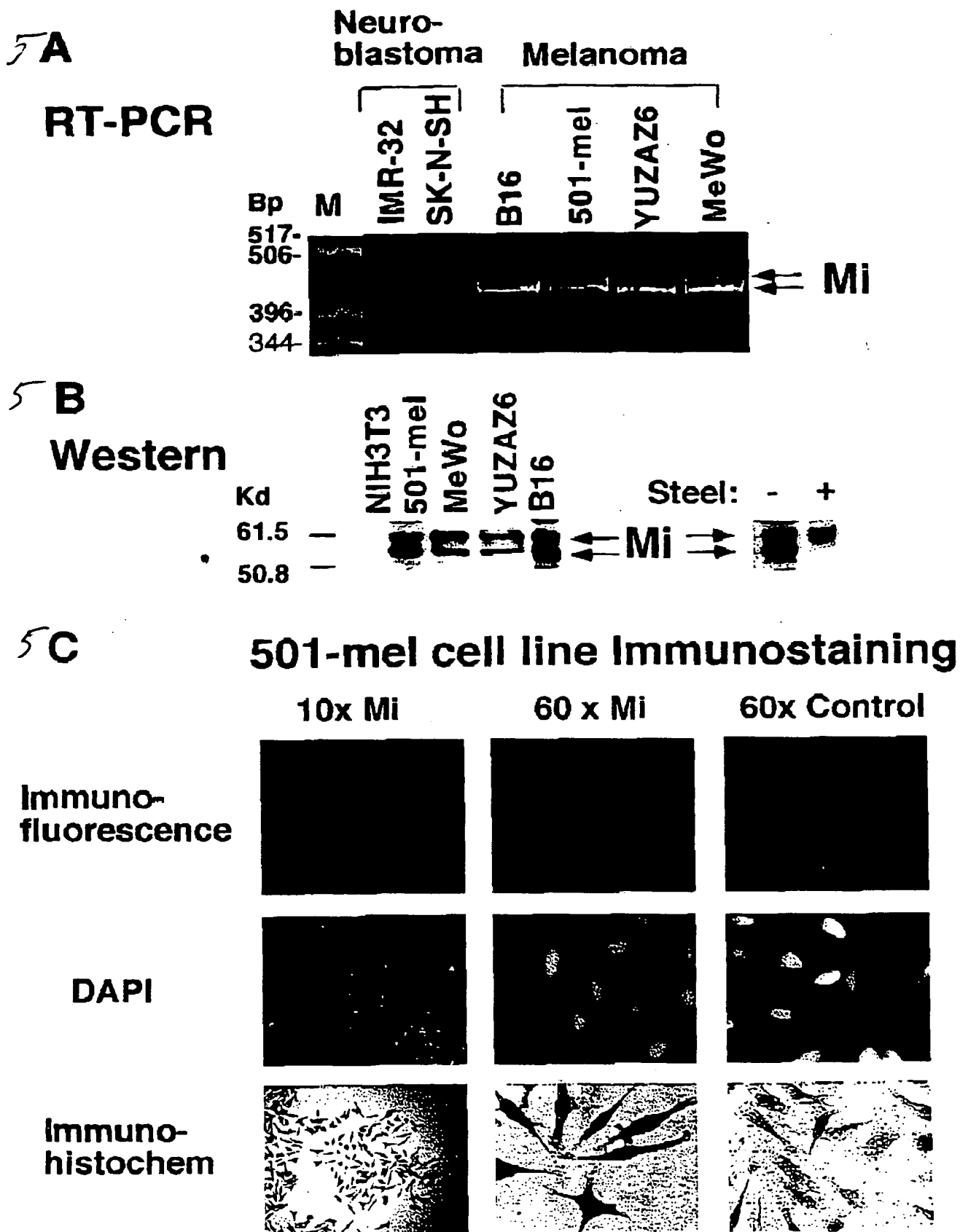

FIGURE 5

**Normal
Skin**



**Benign
Nevus**



**Dysplastic
Nevus**



**Melanoma
In Situ**



H&E

Mi

FIGURE 6

09229283 .011399

Melanoma

Conventional Amelanotic Metastatic

In-Transit

low X high X

H&E



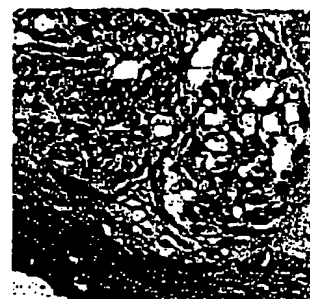

Mi



**HMB
45**



S-100

FIGURE 7

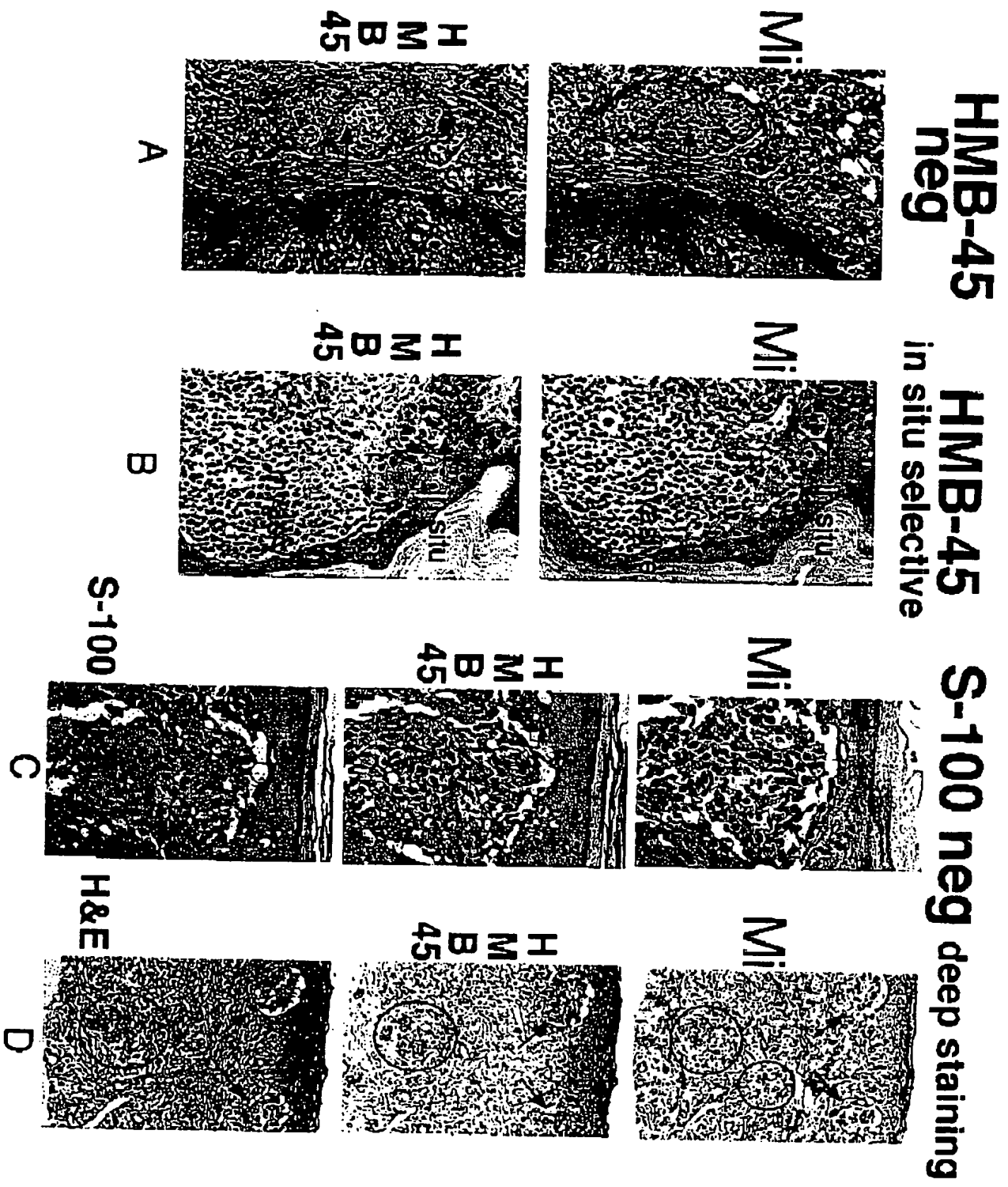

FIGURE 8

09229283 . 011399